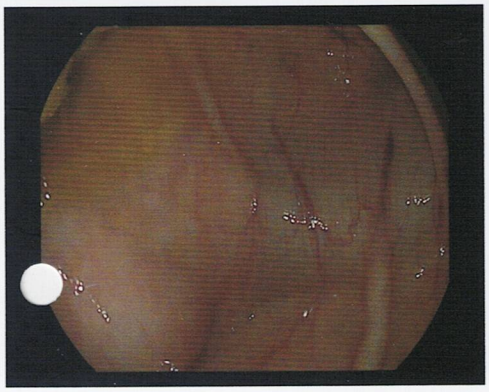
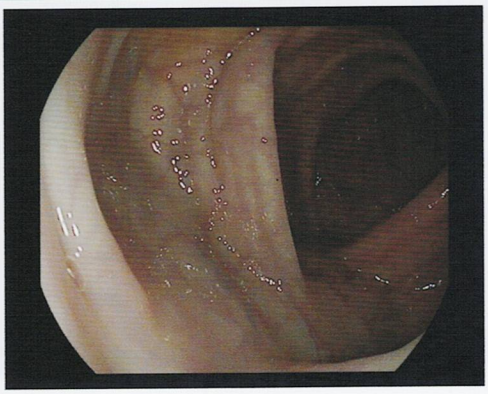
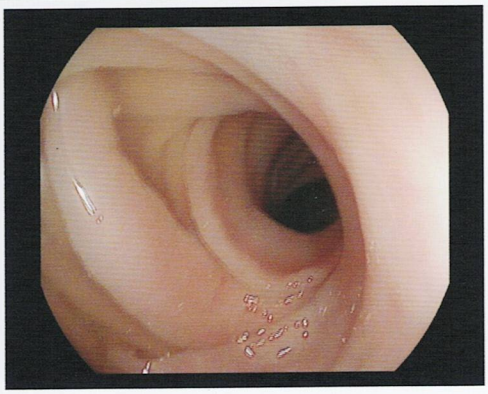
Apollo Imperial HOSPITALS

Zakir Hossain Road, Pahartali, Chattogram - 4202

Identity No.	IHL1037895	**Visit Date**	20 March, 2025
Patient Name	M MOHSIN CHOWDHURY	**Age / Sex**	57 / Male
History	N/A	**Instrument**	EC
Referrer	Dr.A.T.M.MOHIUDDIN CHY.MD(gastroenterology)	**Bed**	OPD

COLONOSCOPY PROCEDURE REPORT

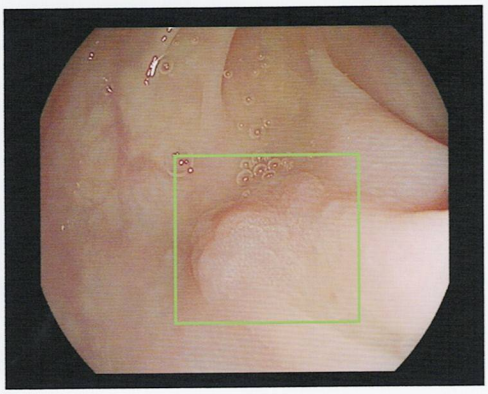
Procedure : COLONOSCOPY

Indication : N/A

Medication : Propofol + Medazolum + TA.+40

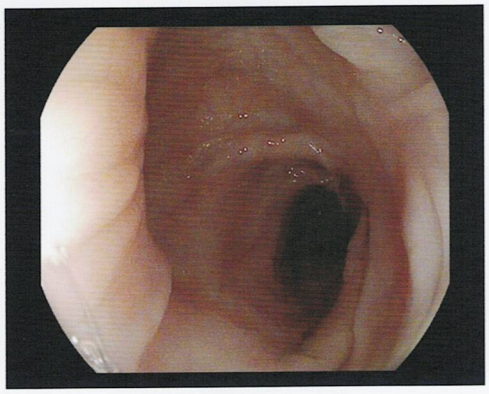
Seen up to the terminal ileum:

Spleenic flexure shows elevated well differentiated growing type lesion / Polyp of approx -15x 15mm.
Few scattered erosions are noted at transverse-descending colon.
The mucosa and lumen of rest of the colon including rectum and anus apppear normal.

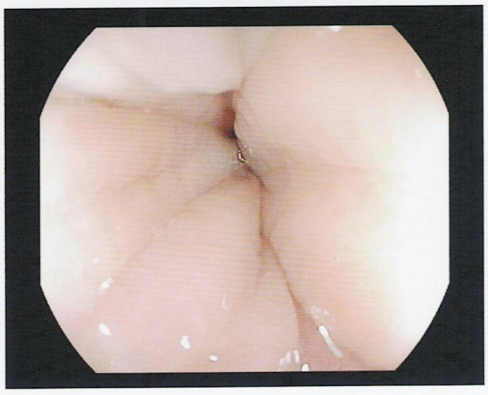


Biopsy: Taken from spleenic flexure lesion for histopathology.

COMMENTS: Suspected growing lesion? / Polyp? at spleenic flexure.
Non-specific erosions at transverse & descending colon.



Therapeutic intervention:
Lesion removed with hot biopsy forcep. Procedure was uneventful.
Cutting and coagulations are done accordingly. Hemostasis maintained.

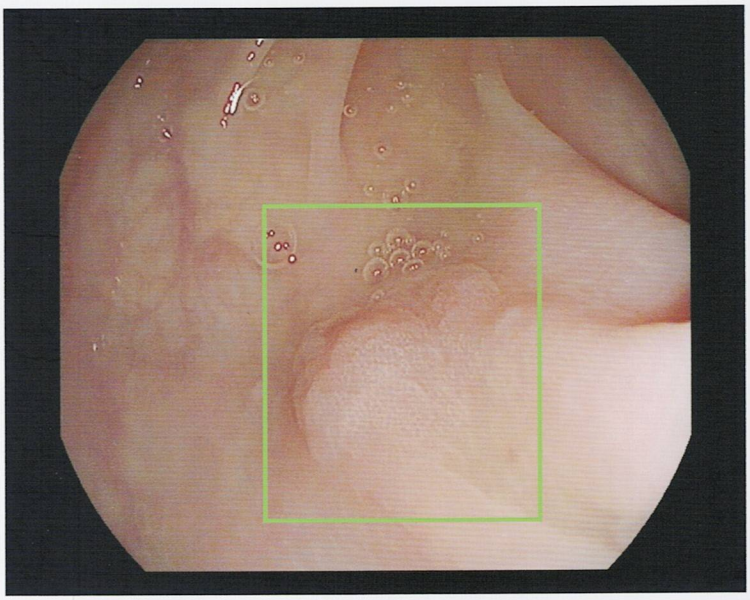


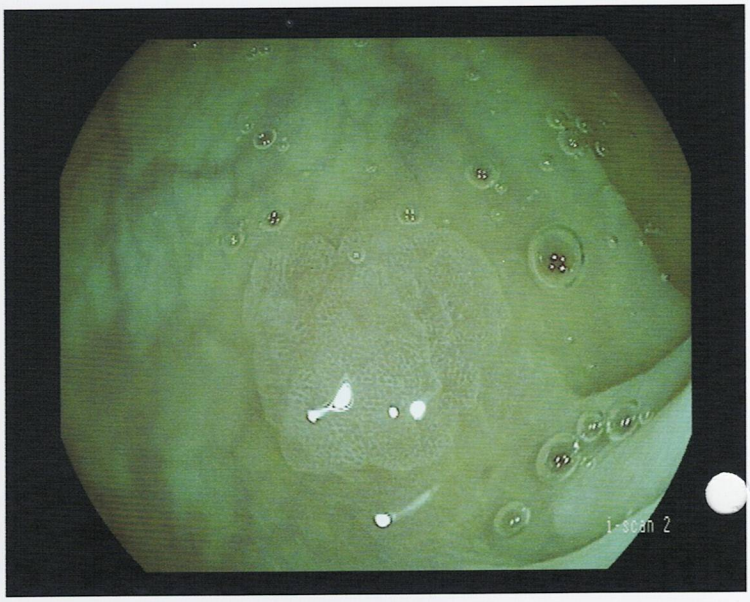
Dr. A T M Mohiuddin Chowdhury
Consultant, Gastroenterology
Apollo-Imperial Hospitals

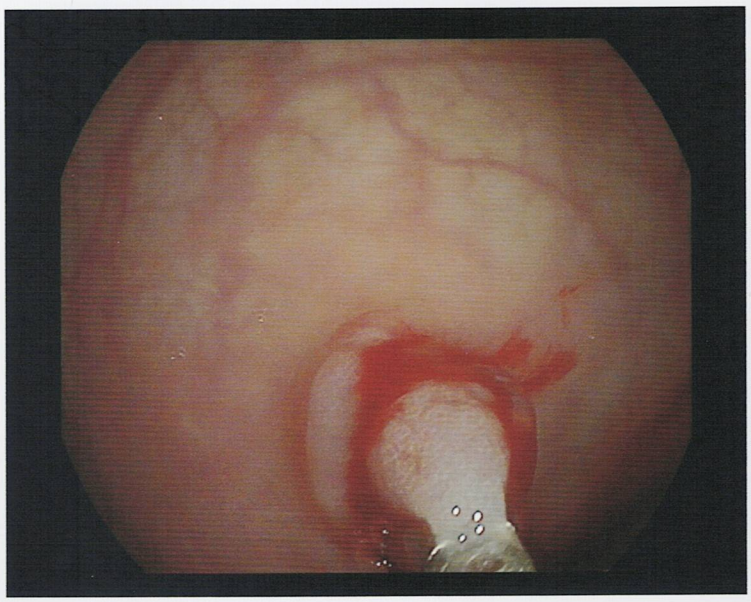
Apollo Imperial HOSPITALS

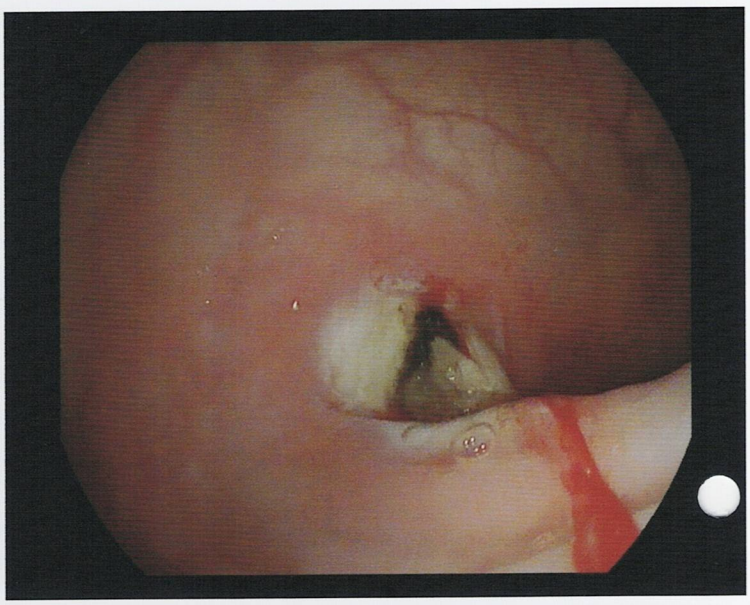
Zakir Hossain Road, Pahartali, Chattogram - 4202

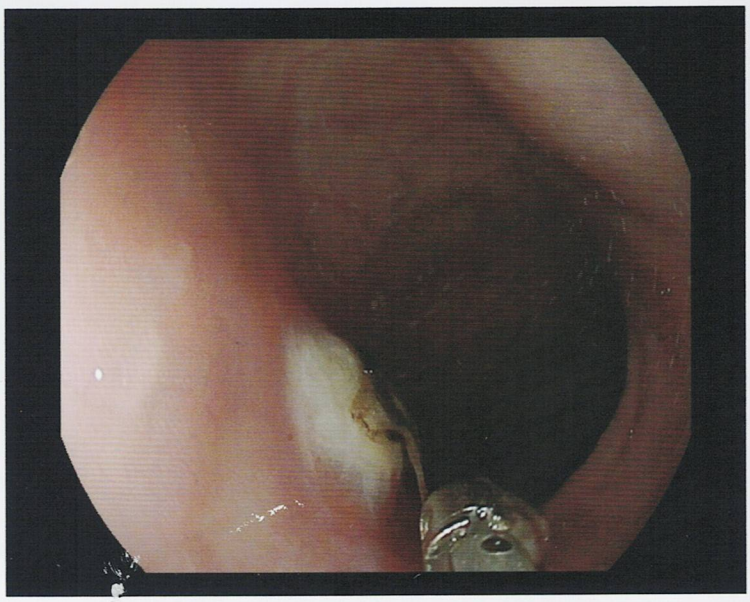
Identity No.	IHL1037895	**Visit Date**	20 March, 2025
Patient Name	M MOHSIN CHOWDHURY	**Age / Sex**	57 / Male

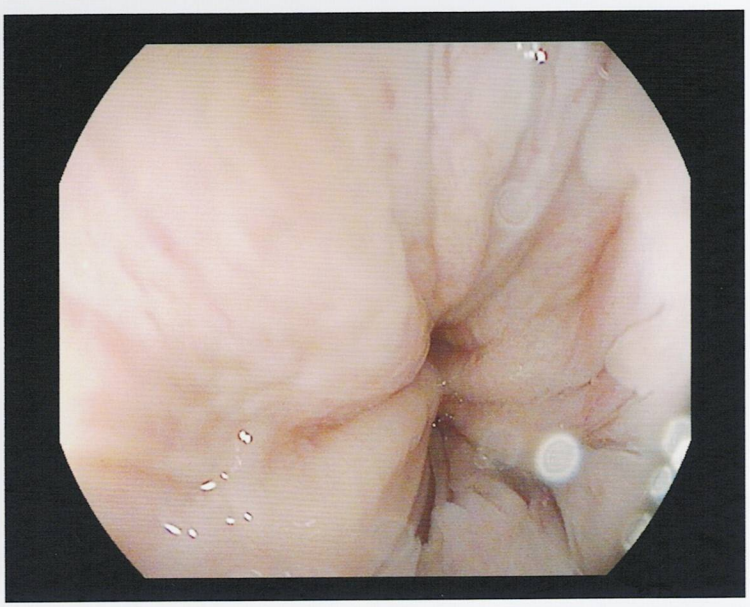












5 years of tender loving care

Apollo Imperial HOSPITALS
(Owned by Imperial Hospital Limited)

DIAGNOSTIC REPORT

MRN	: IHL1037895	Order No	: OD12503384874
Patient Name	: M MOHSIN CHOWDHURY	Collected	: 20/03/2025 01:03 PM
Age/Gender	: 57Y 8M 13D / Male	Received	: 20/03/2025 01:04 PM
Ref. Doctor	: DR. A.T.M. MOHIUDDIN CHOWDHURY MBBS, CCD, MACP, MMed, MDGastroenterology	Reported	: 24/03/2025 01:45 PM
Report No	: 1250000825782	Bed No	:
Patient Type	: OPD	Status	: Finalized

HISTOPATHOLOGY & CYTOPATHOLOGY

HISTOPATHOLOGY - SMALL SPECIMEN | H25-325

Histopathological Diagnosis

Colonic tissue, colonoscopic biopsy: Favor, Non specific chronic inflammation

Clinical Information

Suspected growing lesion ?/ polyp ? at splenic flexure
Non-specific erosions at transverse and descending colon

Clinical Diagnosis

As above

Organ Or Tissue

Colonic tissue

Gross Description

Specimen received in formalin in a container with name and age MRN:
Specimen consists of two gray-white pieces of tissue, the larger one measuring 0.5 x 0.3 x 0.1 cm and the smaller one measuring 0.2 cm in diameter.

Section code:

A1: Totally embedded

Microscopic Description

Sections from the submitted specimen show mucosal epithelium infiltrated with chronic inflammatory cells.
No evidence of malignancy is seen.

---------- End of report----------

RAJESH KANTI SUSHIL
Medical Technologist
Histopathology & Cytopathology

DR. RAHAT ANJUM
MBBS, MCPS(CL.PATH), M.PHIL(PATH)
ASSOCIATE CONSULTANT,
HISTOPATHOLOGY AND CYTOPATHOLOGY
BMDC Reg. No : A-44688

2158/A, Zakir Hossain Road, Khulshi, Chattogram
+88 09612 247 247 | www.aihlbd.org | info@aihlbd.org